Case Report

Lobular Capillary Hemangioma of the Trachea

Qingqing Xu MM¹, Xindao Yin MD•¹, Janesya Sutedjo MM¹, Jun Sun MD¹, Liang Jiang MM¹, Lingquan Lu MB¹

Abstract

As a polypoid form of capillary hemangioma, lobular capillary hemangioma (LCH) most commonly occurs on the cutaneous and mucosal surfaces and is frequently benign in children. Tracheal LCH is a rare benign tumor in adults, with hemoptysis being one of the most serious forms of presentation. A definite diagnosis of LCH depends on its histopathology. In clinical practice, however, radiological characteristics are an important component for making a suggestive diagnosis. We present a case of tracheal LCH and describe its features on computed tomography, pathology, and differential diagnosis. A review of the relevant literature is also provided.

Keywords: Hemoptysis, lobular capillary hemangioma, trachea

Cite this article as: Xu Q, Yin X, Sutedjo J, Sun J, Jiang L, Lu L. Lobular Capillary Hemangioma of the Trachea. Arch Iran Med. 2015; 18(2): 127 - 129.

Introduction

obular capillary hemangiomas (LCHs) are benign, typically painless tumors that occur on the skin and mucosal surfaces. In these lesions, the capillaries display a distinctive lobular arrangement in an edematous, fibroblastic stroma. Histopathologically, LCH was previously termed "pyogenic granuloma", although it is neither induced by bacterial infection nor a true granuloma. The term "lobular capillary hemangioma" was introduced to describe these lesions more accurately.

In about 25% of patients with tracheal neoplasms, especially malignant tumors, hemoptysis will be present.³ Almost all tracheal tumors can be diagnosed by radiologic examination and endoscopy. In this article, we describe a case of LCH of the tracheal mucosa, its differential diagnosis, and its findings on computed tomography (CT). We also review several relevant studies from the literature.

Case report

A 64-year-old man, in good health until experiencing an episode of cough with white sputum of 3 days duration (about 10 mL total) was admitted to our hospital with bloody sputum and recurrent hemoptysis that lasted for a few days (about 20 mL total). He responded poorly to medical treatment with antimicrobials. He had no prior history of foreign body aspiration, dyspnea, dysphagia, hoarseness, trauma, intubation, or airway endoscopy.

On physical examination, the patient's lungs and heart showed no abnormalities. Routine examinations of the ear, nose and throat were unremarkable. Detailed investigations for tuberculosis yielded negative results. Hematologic and clinical laboratory test results were within the normal ranges, and there were no abnormal findings on chest X-ray.

Axial CT images of the chest in the lung window showed a

Authors' affiliation: ¹Department of Radiology, Nanjing First Hospital, Nanjing Medical University, Nanjing Jiangsu, 210006, China.

Tel: +86-25-52271458, Fax: +86-25-52271458, E-mail: y.163yy@163.com Accepted for publication: 27 September 2014 polypoid hyperdense tumor (Figure 1A). Spiral CT with threedimensional reconstruction revealed a polypoid tracheal tumor in the left anterolateral wall of the main trachea. No calcification or fat density shadow in the tumor was detected on CT. The maximum diameter of the mass was about 4 mm. The density of the mass was uncertain because of the small tumor size on plain CT. Nevertheless, a homogeneously marked enhancement was observed after contrast injection, with an average density of 161 HU (Figure 1B).

Bronchoscopy revealed a polypoid tracheal tumor, 0.3 to 0.4 cm in size, with a hyperemic overlying mucosa. Histologic examination revealed numerous capillaries arranged in a lobular pattern, separated by an edematous fibrous stroma accompanied by mild inflammatory changes (Figure 1C). A diagnosis of polypoid LCH was made. While under general anesthesia, the patient underwent endoscopic excision of the mass with flexible biopsy forceps. There was no recurrence after a follow-up of about 8 months, as evidenced by CT and endoscopy.

Discussion

LCH is a common polypoid form of capillary hemangioma that is often found on the skin and oral mucosa.⁴ There are multiple reports of LCH in the nasal cavity, tongue, conjunctiva, penis, duodenum, and colon.^{1,2,4–9} LCH is more common in children, but relatively rare in adults.¹⁰ The pathogenesis of LCH is not well-defined, but postulated etiologies include previous trauma, hormonal shifts, viral oncogenes, and infection, among others.¹¹

Hemoptysis and airway obstruction are the most common symptoms of patients with tracheal LCH. An accurate diagnosis of this condition requires CT and bronchoscopy. The CT features of tracheal LCH are not typical, but LCH lesions usually have a homogeneously marked enhancement after administration of intravenous contrast agent. Pathological diagnosis of this disease can be made from the appearance of numerous capillaries arranged in a lobular pattern, separated by fibrous stroma and accompanied by mild inflammatory changes. In the present case study, the spiral CT finding raised suspicion for LCH and permitted the early diagnosis of the tumor.

Only 7 cases of LCH of the tracheal mucosa have been previously reported in the literature. The average age for patients with

[•]Corresponding author and reprints: Xindao Yin PhD, The Department of Radiology, Nanjing First Hospital, Nanjing Medical University, Nanjing, Jiangsu, 210006, China.

Table 1. Summary of case reports regarding the clinicopathological features of tracheal LCH.

Author	Age (y), M/F	Symptoms	Location	No.	Tumor size (cm)	Treatment	Prognosis
Irani, et al. ¹⁶	72 F	Cough, hemoptysis	3 cm below the vocal cords	-	0.3–0.2	Endoscopic excision	Good (1 y)
Madhumita, et al. ³	40 F	Foreign body sensation, hemoptysis	Right anterolateral wall of the upper third of the trachea	-	1 × 0.5	Endoscopic excision	Good (1 y)
Porfyridis, et al. ¹⁷	17 M	Hemoptysis	Left anterolateral wall of the upper third of the trachea	7	0.4	Endoscopic excision	Good (1 y)
Chawla, et al. ¹⁸	62 M	Hemoptysis	Right wall of the distal trachea	1	ND	Endoscopic excision and laser therapy	ND
Udoji, et al. ¹⁹	55 M	Cough, hemoptysis	Left lateral wall of the distal trachea	-	0.4×0.5	Cryoprobe	Good (3 mo)
Amy, et al. ¹¹	22 M	Cough, hemoptysis	Left posterior wall, 3 cm from the carina	1	1.5-1	Electrocautery	Good (ND)
Shen, et al. ¹⁵	35 M	Cough, bloody sputum	Left lateral wall of the proximal trachea	-	1.5×2.0	Brachytherapy	Good (2 y)
Present case	64 M	Cough, hemoptysis	Left anterolateral wall of the trachea	_	0.4-0.3	Endoscopic excision	Good (8 mo)
ND = not determined.							

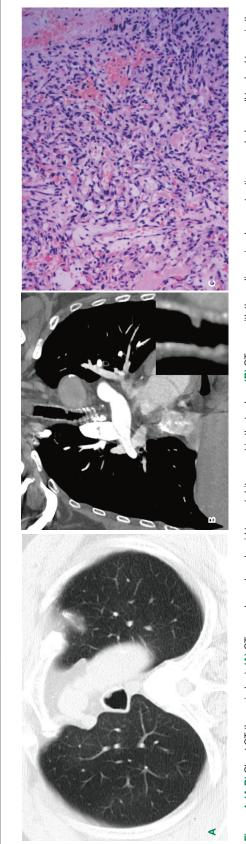

Figure 1. (A-B) Chest CT (lung window). (A) CT scan showed a polypoid tumor (white arrow) in the trachea. (B) CT scan with three-dimensional reconstruction revealed a small tracheal tumor in the left anterolateral wall of the trachea (white arrow). (C) Histological examination revealed numerous capillaries arranged in a lobular pattern. (H&E, 10×).

this tumor, according to the published literature and the present case study, is 46 years. Six of the previously reported cases were solitary lesions, and one was multifocal. LCHs of the tracheal mucosa are typically small lesions, with a maximum size <20 mm on average, and a tumor diameter ranging from 0.2 to 2.0 cm. Patients are more commonly male, ¹² and they usually present with hemoptysis and cough. The CT features are characteristic. A homogeneously marked enhancement is observed after contrast injection, with an average density >100 HU. Attenuation is usually homogeneous.

Many effective treatment modalities have been reported for LCH of the tracheal mucosa, including snare cautery, excision biopsy, plaque radiation, and laser surgery. 13-15 Recurrence of skin and mucosal LCHs after local therapy is well-known; however, neither recurrence nor malignant degeneration has been reported with LCH of the tracheal mucosa. In our patient, the tracheal LCH was removed with biopsy forceps. Subsequently, the patient was asymptomatic. Table 1 summarizes the clinicopathological features of tracheal LCHs in all reported cases, including ours.

In adults, the most frequent causes of hemoptysis are tuberculosis, infectious diseases, malignant tumors, cardiovascular disorders, and other inflammatory diseases. Although rare, LCH should be considered as a possible benign cause of hemoptysis and cough. If the soft-tissue shadow disappears or deforms after episodes of coughing in a chest CT scan, then the possibility of a mucus plug pseudotumor should be considered. However, it important to differentiate mucus plug pseudotumors from tracheal tumors (e.g., adenoma, hamartoma, lipoma, pulmonary carcinoma, etc.).

Tracheal adenomas are relatively common benign tracheal tumors that may show significant, but slower, enhancement compared to LCHs after the administration of intravenous contrast. Hamartomas are rarely found in the trachea; only 10 cases of tracheal hamartoma have been reported in the literature. Octologically, they are characterized by fibromyxoid stroma, cartilage, bronchial cells, adipose tissue, and bone; however, tracheal hamartomas consist mostly of fat tissues. They can be differentiated by the CT value of adipose tissue and bone in the lesion.

Primary tracheal lipomas are remarkably rare, as they most often involve the main bronchial stems.²¹ Pathologically, the primary tracheal lipoma grossly presents as a well-circumscribed, thinly encapsulated, rounded, pale yellow mass composed of mature adipose tissue by microscopic observation. A homogeneous and well-circumscribed lesion of lipid density can be revealed on CT imaging. It is not enhanced when contrast agent is used, owing to a lack of soft tissues.

Finally, pulmonary carcinoma is often accompanied by irritating dry cough, chest pain, emaciation, and other symptoms. Pulmonary carcinomas generally have a significant infiltration of the trachea wall. They can also show local extension into the surrounding tissues and between the cartilaginous rings of the trachea.

In general, a definite diagnosis of tracheal LCHs depends on its histopathology. However, our case with contrast enhancement >100 HU gave a suggestive diagnosis of tracheal LCH. Our case study may provide a reference for clinicians.

Conflict of Interest

The authors declare that they have no competing interests.

Acknowledgment

We thank Wenbin Huang, Department of Pathology, Nanjing Medical University Affiliated Nanjing Hospital (Nanjing First Hospital) for assistance with Pathology.

References

- Mills SE, Cooper PH, Fechner RE. Lobular capillary hemangioma: the underlying lesion of pyogenic granuloma. A study of 73 cases from the oral and nasal mucous membranes. *Am J Surg Pathol*. 1980; 4: 470 – 479.
- Fechner RE, Cooper PH, Mills SE. Pyogenic granuloma of the larynx and trachea. A causal and pathologic misnomer for granulation tissue. *Arch Otolaryngol*. 1981; 107: 30 – 32.
- Madhumita K, Sreekumar KP, Malini H, Indudharan R. Tracheal haemangioma: case report. *J Laryngol Otol*. 2004; 118: 655 – 658.
- Jafarzadeh H, Sanatkhani M, Mohtasham N. Oral pyogenic granuloma: a review. J Oral Sci. 2006; 48: 167 – 175.
- Gunduz K, Shields CL, Shields JA, Zhao DY. Plaque radiation therapy for recurrent conjunctival pyogenic granuloma. *Arch Ophthalmol*. 1998; 116: 538 539.
- Hirakawa K, Aoyagi K, Yao T, Hizawa K, Kido H, Fujishima M. A case of pyogenic granuloma in the duodenum: successful treatment by endoscopic snare polypectomy. *Gastrointest Endosc.* 1998; 47: 538 – 540
- Chen TC, Lien JM, Ng KF, Lin CJ, Ho YP, Chen CM. Multiple pyogenic granulomas in sigmoid colon. *Gastrointest Endosc.* 1999; 49: 257 259.
- Sheth SN, Gomez C, Josephson GD. Pathological case of the month. Diagnosis and discussion: pyogenic granuloma of the tongue. *Arch Pediatr Adolesc Med.* 2001; 155: 1065 – 1066.
- Spinelli C, Di Giacomo M, Bertocchini A, Loggini B, Pingitore R. Multiple pyogenic granuloma of the penis in a four-year-old child: a case report. Cases J. 2009; 2: 7831.
- Walner DL, Parker NP, Kim OS, Angeles RM, Stich DD. Lobular capillary hemangioma of the neonatal larynx. Arch Otolaryngol Head Neck Surg. 2008; 134: 272 – 277.
- Amy FT, Enrique DG. Lobular capillary hemangioma in the posterior trachea: a rare cause of hemoptysis. Case Rep Pulmonol. 2012; 2012: 592524.
- Harris MN, Desai R, Chuang TY, Hood AF, Mirowski GW. Lobular capillary hemangiomas: an epidemiologic report, with emphasis on cutaneous lesions. *J Am Acad Dermatol*. 2000; 42: 1012 – 1016.
- Park SY, Park CH, Lee WS, Kim HS, Choi SK, Rew JS. Pyogenic granuloma of the duodenum treated successfully by endoscopic mucosal resection. *Gut Liver*. 2009; 3: 48 – 51.
- Okada N, Matsumoto T, Kurahara K, Kanamoto K, Fukuda T, Okada Y, et al. Pyogenic granuloma of the esophagus treated by endoscopic removal. *Endoscopy*. 2003; 35: 375.
- Shen J, Liu HR, Zhang FQ. Brachytherapy for tracheal lobular capillary haemangioma (LCH). J Thorac Oncol. 2012; 7: 939 940.
- Irani S, Brack T, Pfaltz M, Russi EW. Tracheal lobular capillary hemangioma: a rare cause of recurrent hemoptysis. *Chest.* 2003; 123: 2148 – 2149.
- Porfyridis I, Zisis C, Glinos K, Stavrakaki K, Rontogianni D, Zakynthinos S, et al. Recurrent cough and hemoptysis associated with tracheal capillary hemangioma in an adolescent boy: a case report. *J Thorac Cardiovasc Surg.* 2007; 134: 1366 – 1367.
- Chawla M, Stone C, Simoff MJ. Lobular capillary hemangioma of the trachea: the second case. *J Bronchology Interv Pulmonol*. 2010; 17: 238 – 240.
- Udoji TN, Bechara RI. Pyogenic granuloma of the distal trachea: a case report. J Bronchology Interv Pulmonol. 2011; 18: 281 – 284.
- Cetinkaya E, Gunluoglu G, Eyhan S, Gunluoglu MZ, Dincer SI. A hamartoma located in the trachea. *Ann Thorac Cardiovasc Surg*. 2011; 17: 504 – 506.
- Morton SE, Byrd RP Jr., Fields CL, Roy TM. Tracheal lipoma: a rare intrathoracic neoplasm. South Med J. 2000; 93: 497 – 500.